

relatório ECG holter

nome:CLEUTON PEREIRA DE SOUZA

sexo:masculino

idade:44Ano

Departamento:

Leito N.:

Admissão N.:

Caso N.:

ID: 0000347

Inicar2025.03.12 09:01:00

Parar2025.03.13 09:17:12

tempo total24:16:12

FC:			tempo de pausa:
FC média:	70		Pausa Beats that R-R > 2500 ms: 0
min FC:	60	tempo: 2025.03.13 04:31:03	
max FC:	120	tempo: 2025.03.12 15:41:12	
total de batidas:	101915		
batidas anormais:	0		
Por mil anormal:	0		

S:			V:		
S total	0	Single: 0 SVE	V total:	0	Single: 0 VE
par total S	0	Total: 0 SVE	par total V:	0	Total: 0 VE
bigeminal	0	Total: 0 SVE	bigeminal	0	Total: 0 VE
trigeminal	0	Total: 0 SVE	trigeminal	0	Total: 0 VE
Total S Run:	0	Total: 0 SVE	Total V Run:	0	Total: 0 VE
S por mil:	0		V por mil	0	
max S no mim	0		max V no mim	0	

HRV(dominio do tempo):		ST:				
SDNN (ms) :	176.4	elevação		depressão		
SDANN (ms) :	331.0					
rMSSD (ms) :	136.5					
PNN50 (%) :	20.7					
CV :	0.11					
HRV(Domínio de frequência):(ms*ms)						
Energia:	14462.7	V1:	0	0.2	0	0.1
ULF :	5546.0					
VLF :	5713.1	V3:	103	0.2	28	0.1
LF :	1635.3					
HF :	1568.4	V5:	0	0.2	0	0.1

conclusão

interpretação física

grafico HRV



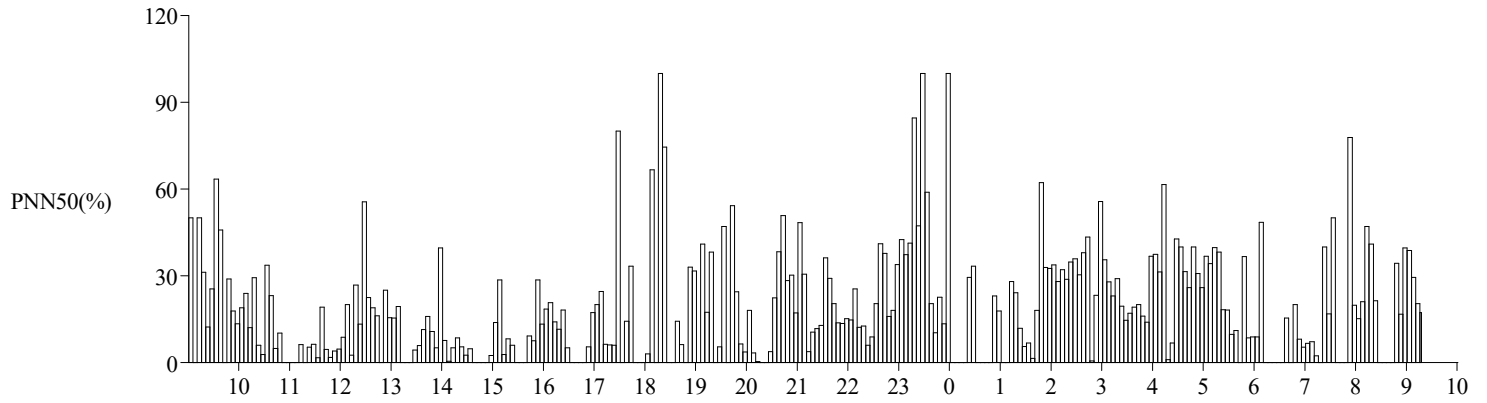

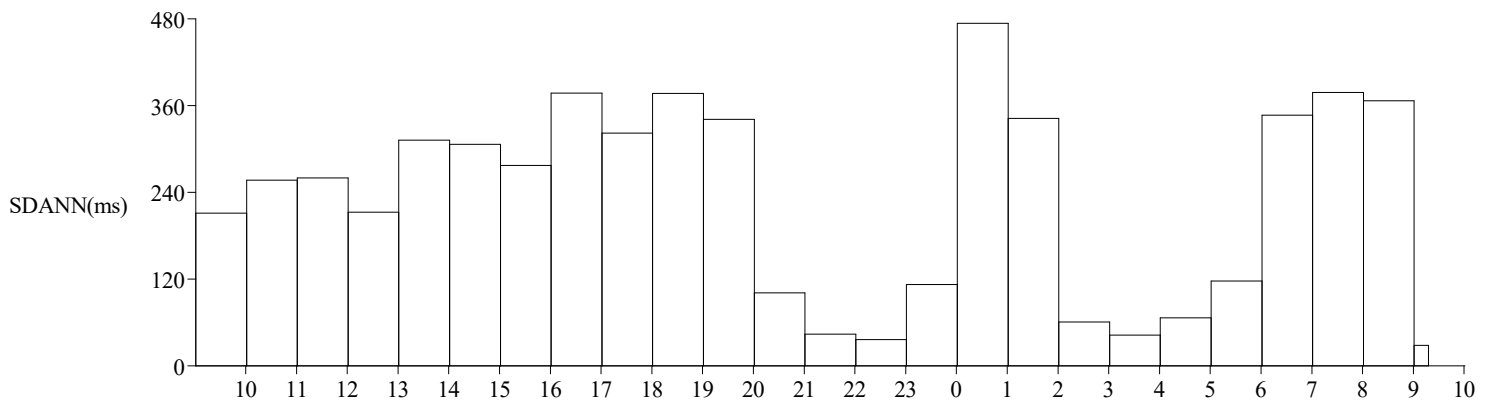

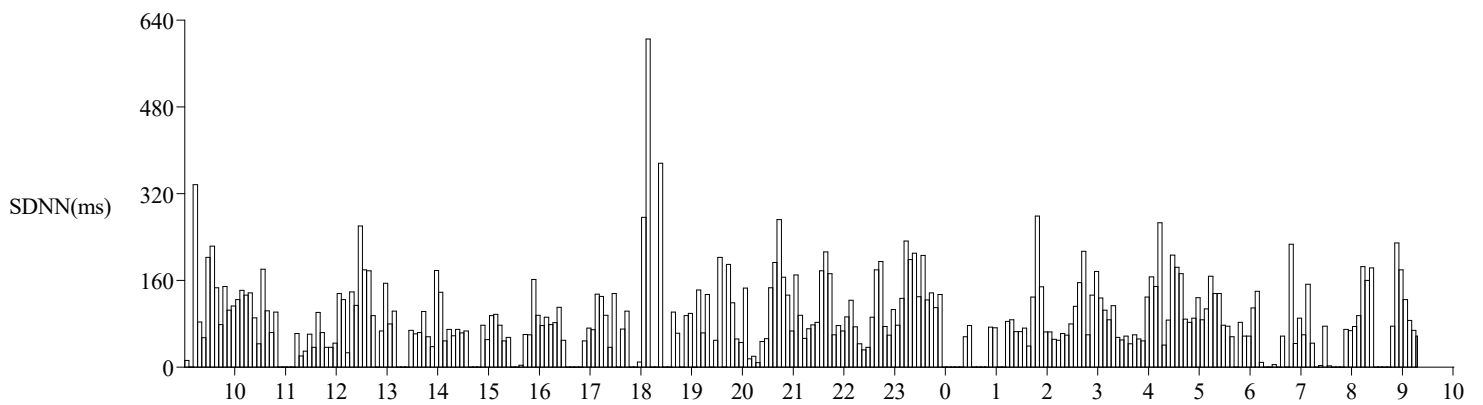

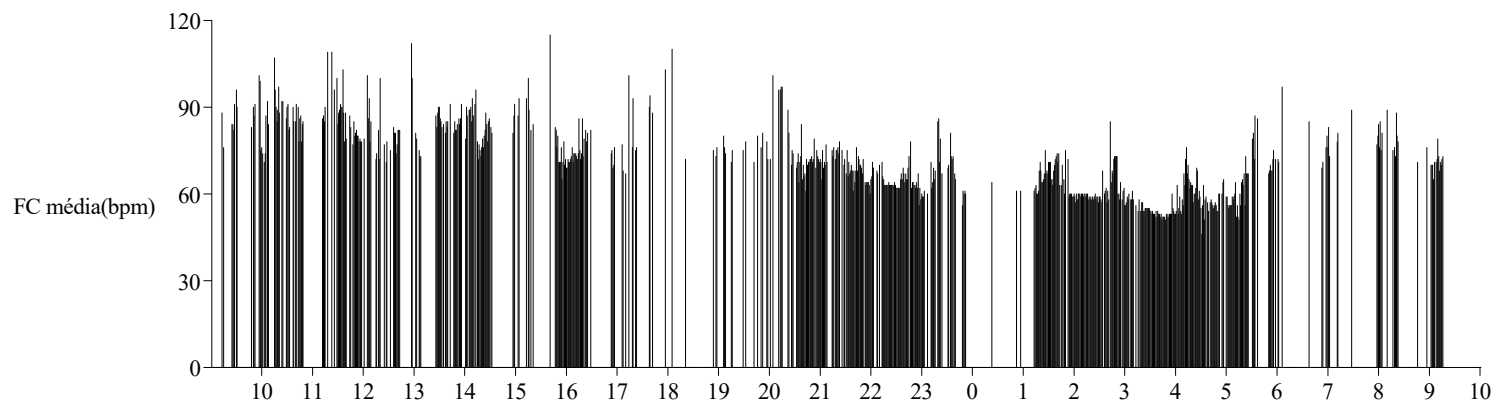

CLEUTON PEREIRA DE SOUZAeletrocardiograma dinamico

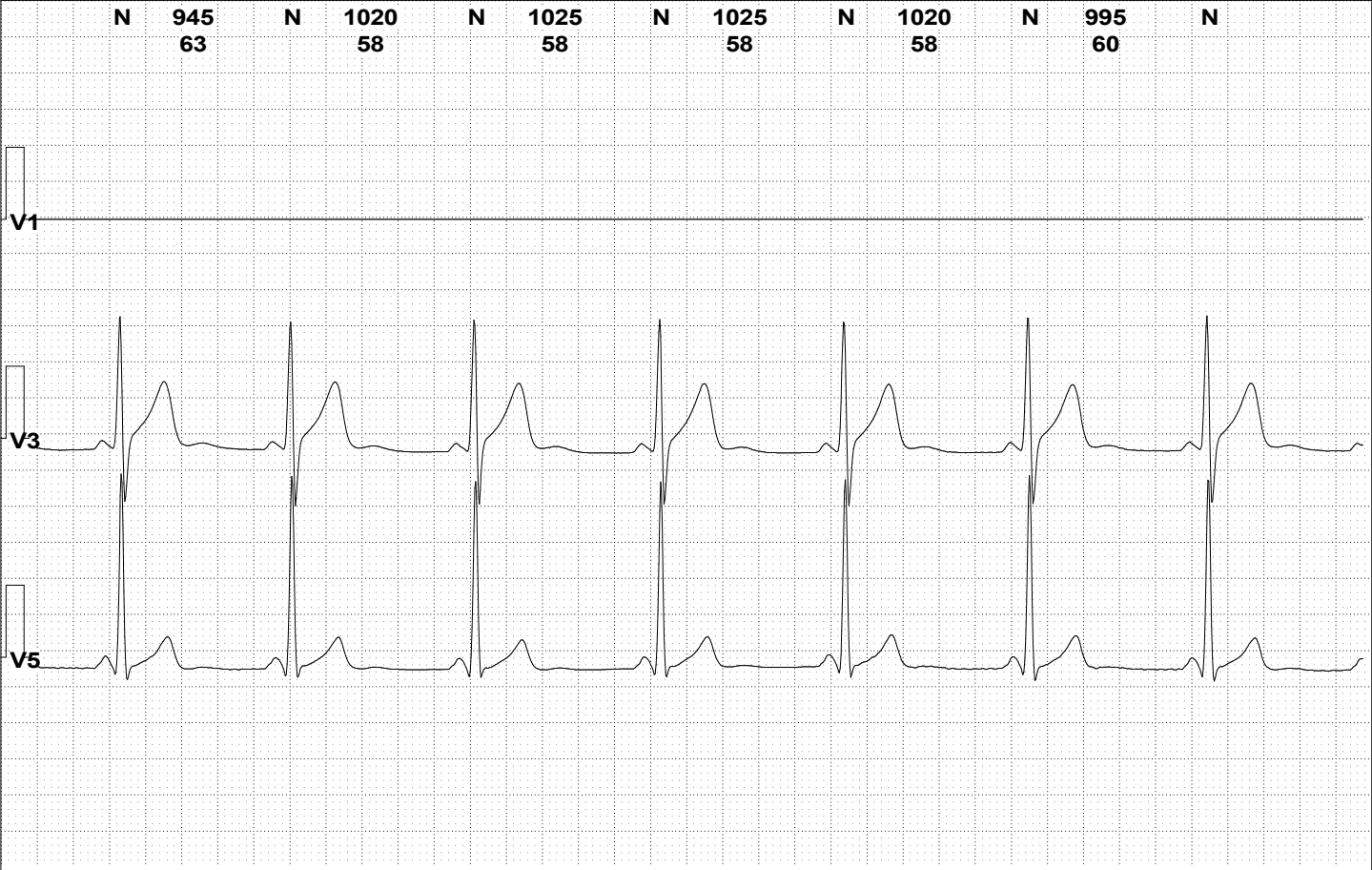

data:2025.03.13	tempo: 02:23:28	classe: MinHR	FC: 60	ganho: 10 mm/mV
-----------------	-----------------	---------------	--------	-----------------

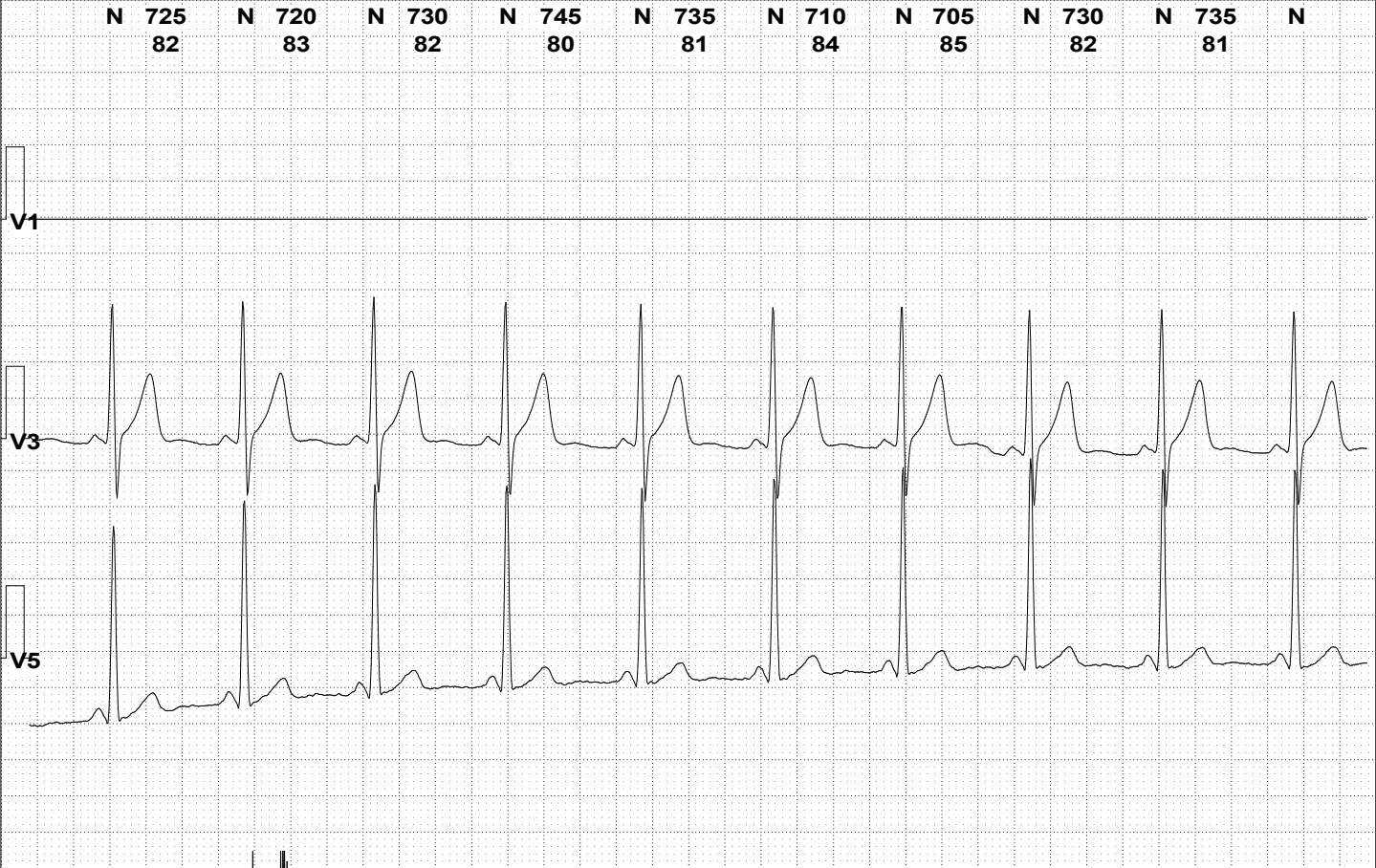

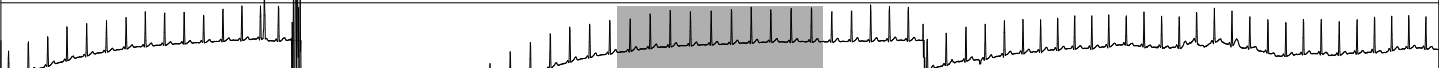

data:2025.03.12	tempo: 11:12:30	classe:	FC: 82	ganho: 10 mm/mV
-----------------	-----------------	---------	--------	-----------------

CLEUTON PEREIRA DE SOUZAeletrocardiograma dinamico



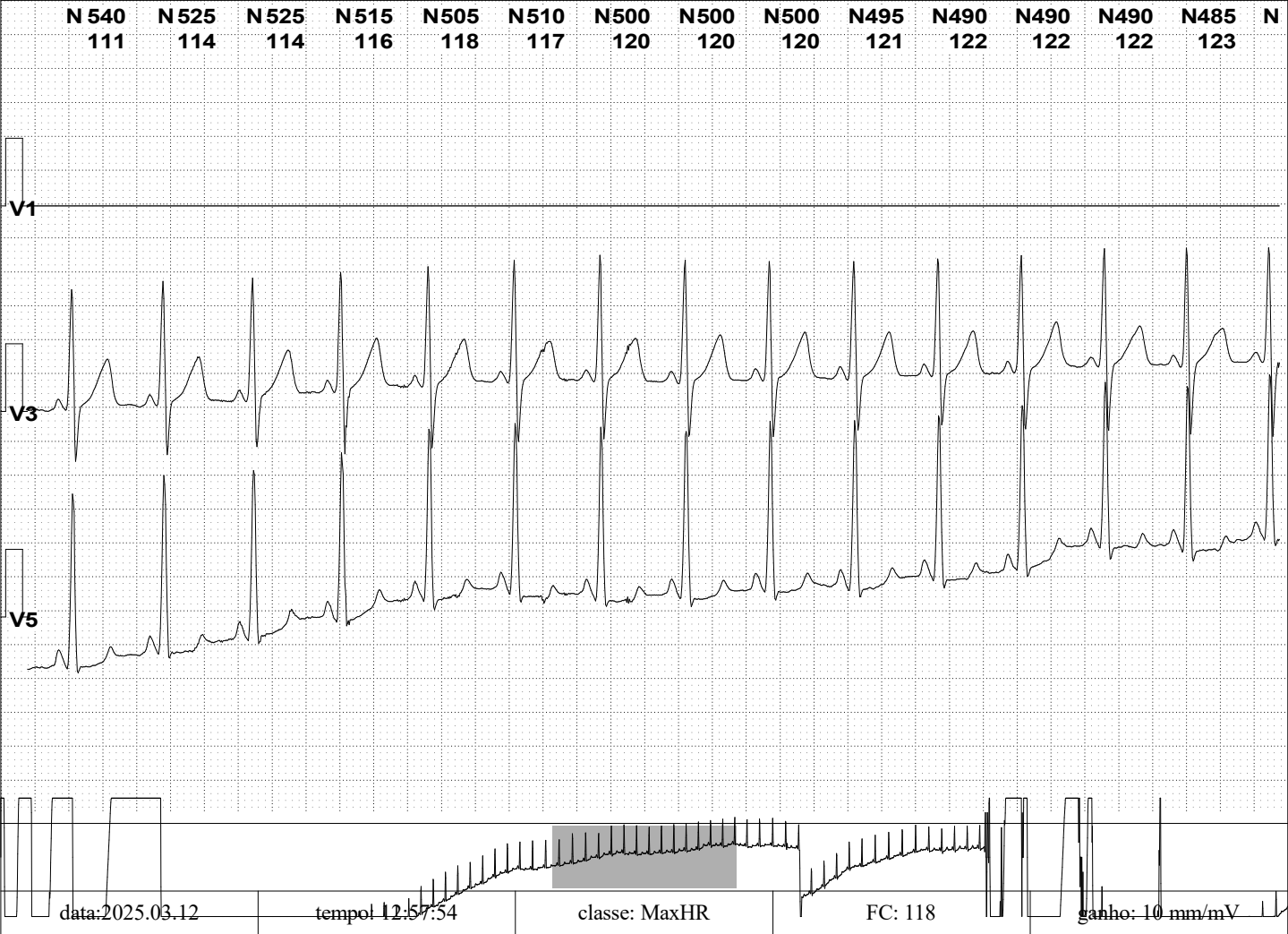

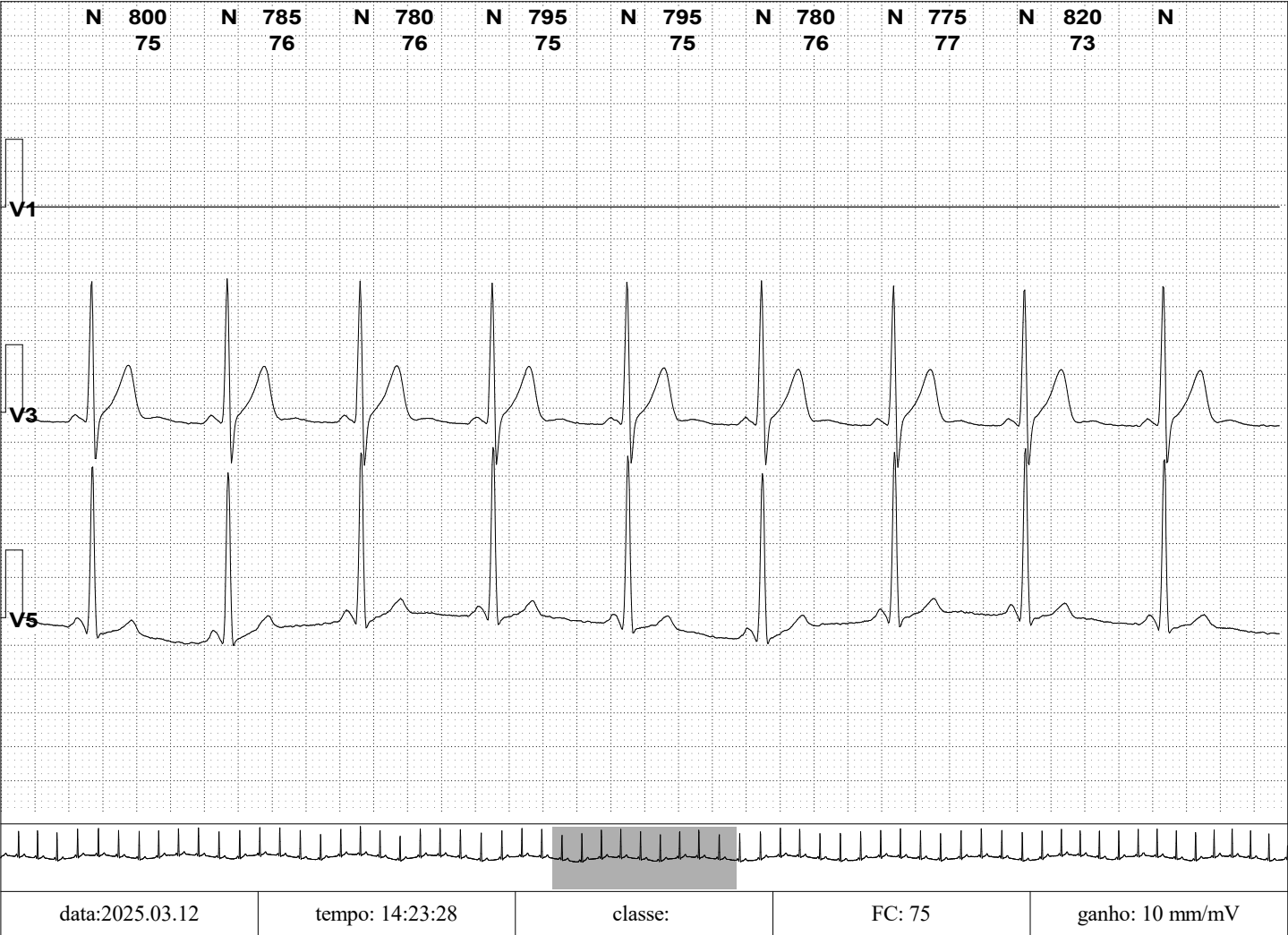

CLEUTON PEREIRA DE SOUZAeletrocardiograma dinamico



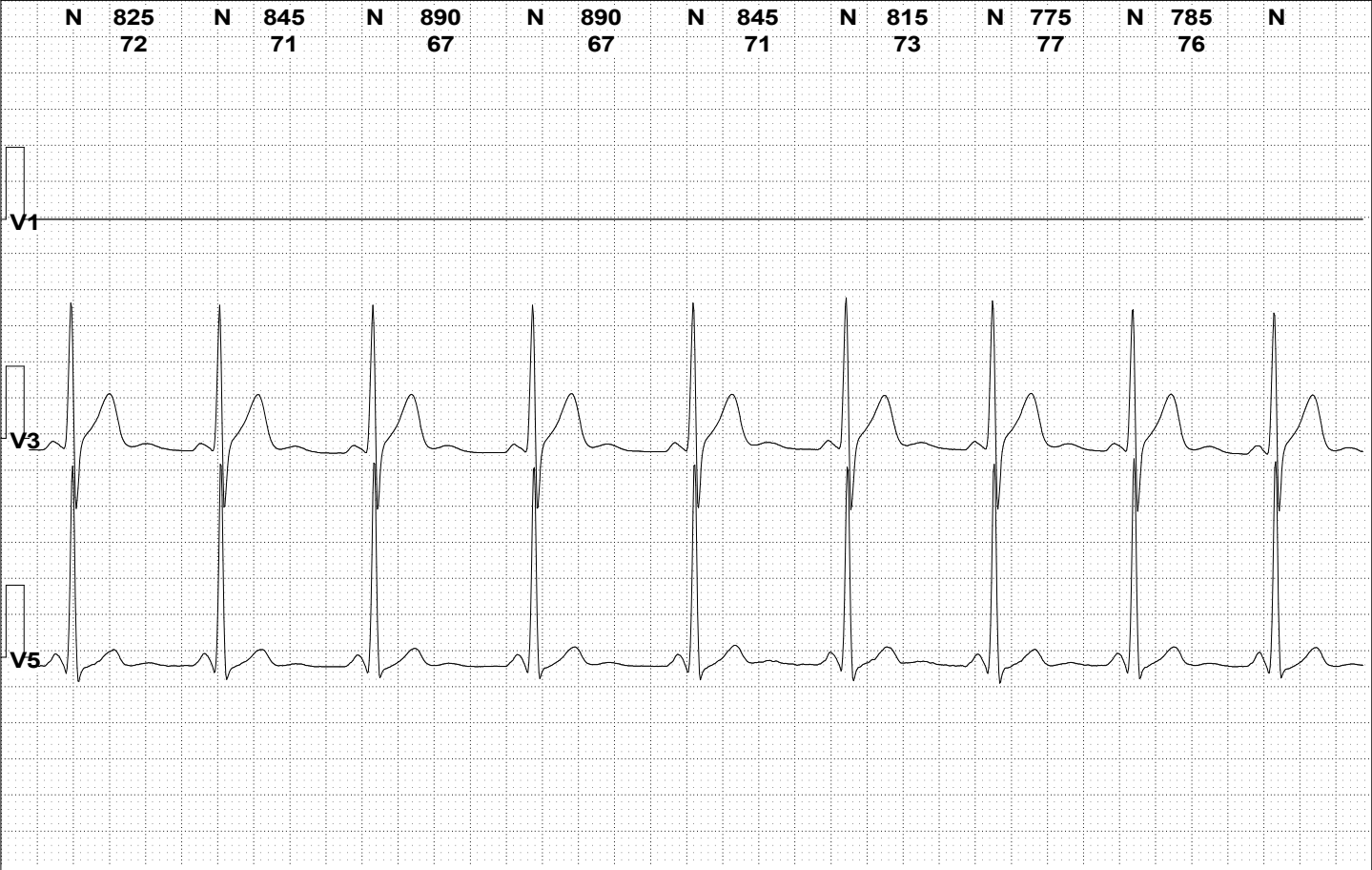

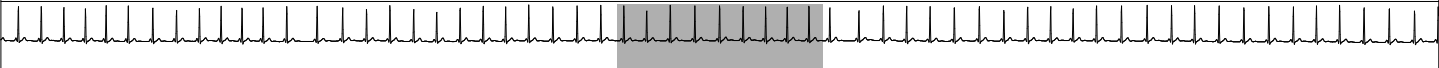

data:2025.03.12	tempo: 20:59:28	classe:	FC: 72	ganho: 10 mm/mV
-----------------	-----------------	---------	--------	-----------------



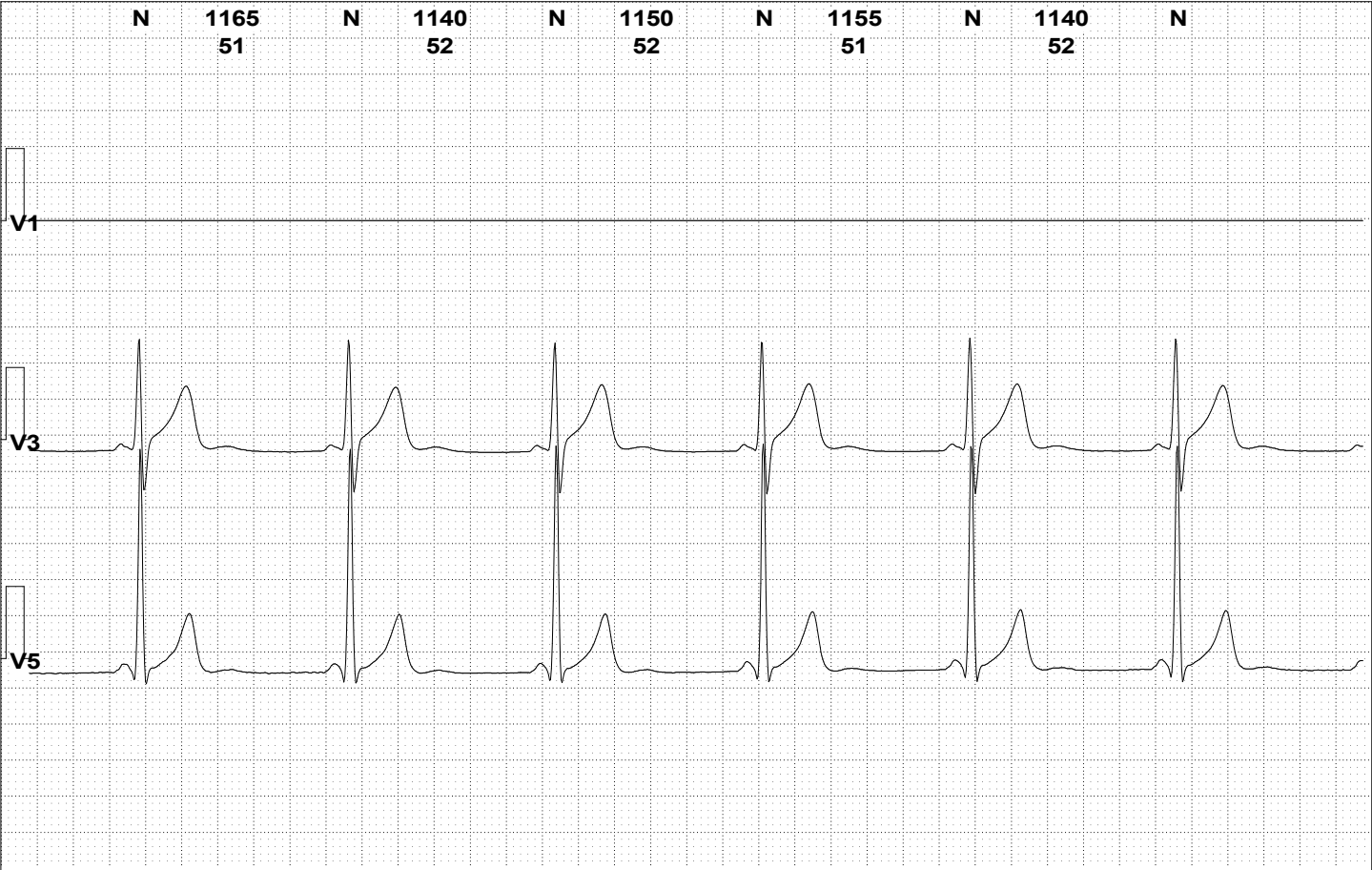

data:2025.03.13	tempo: 03:45:28	classe:	FC: 51	ganho: 10 mm/mV
-----------------	-----------------	---------	--------	-----------------

CLEUTON PEREIRA DE SOUZAeletrocardiograma dinamico

